A Vanishing Gastric Submucosal Lesion

Vishal Sharma*, Arka De, Sandeep Lamoria and Brinder Mohan S Lamba

Department of Gastroenterology, Postgraduate Institute of Medical Education and Research, Dr. Ram Manohar Lohia Hospital, Delhi, India

ARTICLE INFO Article history: Received: 21 October 2016 Accepted: 17 January 2017

ONLINE:

DOI 10.5001/omj.2017.49

30-year-old male was admitted with recurrent episodes of abdominal pain and an episode of coffee ground vomiting. The patient had been symptomatic for two years with multiple episodes of abdominal pain that were severe enough to need hospitalization on two occasions. He had a history of chronic alcohol abuse for 12 years and used to drink alcohol daily.

On examination, epigastric tenderness was present, and serum amylase and lipase were elevated at 1108 U/L and 1870 U/L, respectively. An esophagogastroduodenoscopy was done, which

revealed a submucosal lesion firm on probing with closed biopsy forceps in the body of the stomach towards the posterior wall [Figure 1] and a small clean-based ulcer in the duodenal bulb. The antral biopsy for *Helicobacter pylori* was negative. The patient underwent a computed tomography scan [Figure 2 and 3].

Question

- 1. What is the diagnosis?
- a. Gastrointestinal stromal tumor.

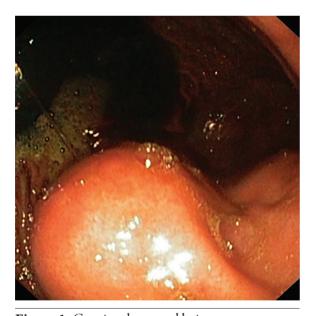

Figure 1: Gastric submucosal lesion.

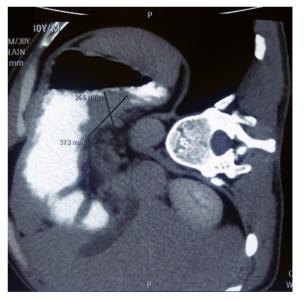

Figure 2: Computed tomography of the gastric wall.

CME CREDIT

You may earn CME credits by reading the quiz and answering the questions online. Answers for the quiz can be found online (www.omjournal.org). CME credits are awarded by Oman Medical Specialty Board by the Continued Professional Development Department.

VISHAL SHARMA, ET AL.

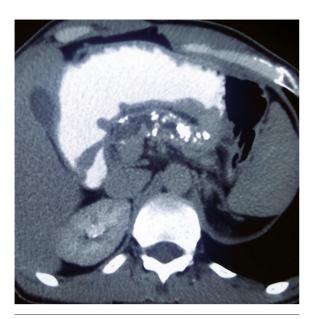

Figure 3: Computed tomography scan of the pancreas.

- b. Gastric varix.
- c. Pancreatitis related inflammatory changes of stomach.

Answers to the quiz, and the full article, can be found online at www.omjournal.org.